Changes in Macular Oedema by Optical Coherence Tomography in Patients Receiving Intravitreal Bevacizumab: A Retrospective Observational Hospital Based Study

AJIT K JOSHI<sup>1</sup>, NIMISHA LAHKAR<sup>2</sup>, PAURNIMA U BODHANKAR<sup>3</sup>, ABHINANDAN N PATIL<sup>4</sup>

(00)) 9Y- NO-ND

## ABSTRACT

**Ophthalmology Section** 

**Introduction:** Collection of fluid in the macula is called macular oedema. It is a manifestation of various pathologies, main being diabetic retinopathy. Since the burden of the disease is immense and can cause blindness, its early detection and treatment are of utmost necessity. Optical Coherence Tomography (OCT) is a fast, efficacious and easy diagnostic tool for detecting macular oedema at the earliest and hence is used widely now. Intravitreal Injection Bevacizumab (IVB) is an anti Vascular Endothelial Growth Factor (anti-VEGF) agent effective in the treatment of macular oedema and is cost effective compared to its contemporaries.

**Aim:** To study the clinical effectiveness of IVB as measured by Spectral Domain-Optical Coherence Tomography (SD-OCT) changes in macular thickness in patients with macular oedema.

**Materials and Methods:** This was a retrospective analysis of 32 eyes of 30 patients with macular oedema due to various retinal pathologies that underwent IVB and followed-up for a period of minimum 6 months. The outcomes were measured on SD-OCT at baseline then at one month, three months and six months. Morphological changes were also analysed through the

OCT pictures. Paired t-test and chi-square test were used for statistical analysis.

Results: The Central Foveal Thickness (CFT) reduced from 445.28±155.87 µm at baseline to 334.44±100.42 µm at one month which was statistically significant (p<0.001) and the Parafoveal Thickness (PFT) reduced from 452.70±131.95 µm at baseline to 353.09±100.92 µm at one month which was also statistically significant (p<0.001). This decrease in macular oedema continued at three months and six months follow-up. The improvement in visual acuity was also significant from baseline to one month and six months follow-up. Sixteen eyes (50%) received a second injection and 9 (28.12%) eyes received a third injection as well. None of the patients showed serious ocular and systemic sideeffects of the drug in the present study. Along with the retinal thickness, morphological changes in OCT biomarkers namely cystoid spaces, Hyper-Reflective Foci (HRF), Serous Macular Detachment (SMD) and Ellipsoid Zones (EZ) were also analysed at baseline then at one, three and six months follow-up.

**Conclusion:** IVB has promising morphometric and functional outcomes in macular oedema of various retinal pathologies as a primary treatment modality in real world scenario.

Keywords: Diabetic retinopathy, Ellipsoid zone, Retinal vein occlusion, Visual acuity

# INTRODUCTION

Collection of fluid in the macula is called macular oedema and when the fovea is involved, it results in decreased visual acuity [1]. Macular oedema occurs in a large number of pathological conditions such as Age-Related Macular Degeneration (ARMD), diabetic retinopathy, hereditary retinal degenerations, Retinal Vein Occlusion (RVO), Choroidal Neovascular Membrane (CNVM), after cataract surgery, Epiretinal Membrane (ERM) and uveitis. The impact of non-communicable diseases is immense due to a rapidly growing geriatric population and this has led to a substantial increase in the number of patients suffering from these retinal disorders [2]. Hence, the clinical burden is enormous and this makes early detection as well as, effective management crucial to counteract the vision loss, caused by these diseases.

OCT is a non-contact, diagnostic method, which uses infrared light to analyse retinal structures by means of high- resolution tomographic cross-sections [3]. It is built on the principle of Michelson interferometry. OCT specialises in identification, localisation, quantification and long-term follow-up of retinal disorders. The Spectral or Fourier domain OCT (SD-OCT) has now replaced the older Time-domain OCTs. Hence, its advent has caused major improvements in technology and increased rapidity of diagnosis [4]. Till the advent of anti-VEGF, macular laser photocoagulation was practised as the gold standard treatment for macular oedema. The discovery of anti-VEGFs was a breakthrough in the management of macular oedema. Bevacizumab (Avastin, Genentech/Roche) is one such anti-VEGF, which targets all isoforms of VEGF. It was initially developed for chemotherapy of colorectal carcinoma [5].

In the current clinical scenario of a developing country like India, Bevacizumab (Avastin, Genentech/Roche) has emerged as a much cheaper option than its contemporaries Ranibizumab and Aflibercept. Comparative effectiveness research showed that IVB and Ranibizumab (IVR) had equal efficacy in treatments of Neovascular ARMD and Diabetic Macular Oedema (DME) [2]. Thus, subsequently, it gained widespread access as an off label medication in the field of ophthalmology for treatment of neovascular disorders [6].

IVB is associated with minimal complications, which include Intraocular Pressure (IOP) spikes, vitreous haemorrhage, endophthalmitis, anterior uveitis and tractional retinal detachment. Rare Serious Systemic Adverse Events (SSAEs) like hypertension, arterial thromboembolic events, venous thromboembolism, heart failure and vascular death, have been reported in few studies though never found statistically significant [2].

Single to multiple doses of the injection is usually required with or without other supportive treatments. Depending on the effect of one injection, it was decided about further requirement of more injections or other alternate therapy, if macular oedema fail to resolve. This study was conducted with the aim to study the efficacy of IVB over a period of six months in patients with macular oedema secondary to various pathologies. Response to the IVB in the form of functional recovery along with, resolution of macular oedema on SD-OCT was studied. Intra and post-procedural, as well as drug-related side-effects, were noted down.

## **MATERIALS AND METHODS**

This was a retrospective observational longitudinal study done upon 32 eyes of 30 patients with macular oedema due to various retinal pathologies, who underwent IVB (Avastin) from January 2018 to April 2019 at a Tertiary care hospital in Western Maharashtra, India. Data from case record of patients were included and the saved OCT pictures were analysed.

Institutional Ethical Committee (IEC) approval {BV (DU)MC&H/ Sangli/IEC/366/19} and written informed consent were obtained from the patient for this study, also separate consent was obtained for using the data for research purpose. The off-label use of the drug, its potential risks and benefits were clearly explained to the patients and their relatives.

**Inclusion criteria:** The study included data for patients 40 years and above, of both genders, having macular oedema due to different retinal disorders. Data were included only if there was a minimum follow-up of six months.

**Exclusion criteria:** The study excluded data for patients who had vitreous haemorrhage, macular oedema post cataract surgery (pseudophakic macular oedema) and patients who had already taken some other form of treatment before the injection such as Pan Retinal Photocoagulation (PRP) and vitrectomy.

The patients underwent Best Corrected Visual Acuity (BCVA) measurement using LogMAR chart; ophthalmic examination by using slit lamp biomicroscopy and IOP recorded using Goldmann Applanation tonometer.

Baseline central retinal characteristics were analysed using the OCT (Optovue) through a dilated pupil. The SD-OCT machine used for the study has 3D real time acquisition with 6 mm  $\times$  6 mm retina thickness map, 7 line high resolution Raster and 250  $\mu$  separation.

As per hospital protocol, culture sensitivity, gram positivity and potassium hydroxide (KOH) mount were carried out for every new vial of injection bevacizumab. All injections were performed under topical anaesthesia. Moxifloxacin eye drop was started 24 hours before the injection. A normal blood sugar report of respective patients was obtained before giving the injection. Under all sterile and aseptic conditions, first, the eye was anaesthetised using topical proparacaine hydrochloride 0.5% and then 5% Povidone-iodine solution was instilled in the conjunctival sac. Then 0.1 mL Bevacizumab was injected into the mid-vitreous, 3.5 mm and 3 mm posterior to the limbus in the temporal quadrant in phakic and pseudophakic eyes respectively, with a 1cc syringe and 32-gauge needle. Topical moxifloxacin eye drop was instilled four times daily for one month post-injection.

Patients were examined at baseline, one month, three month and six months after the injection by taking their OCT and BCVA.

Preparation of patient and technique for acquiring OCT (As per hospital protocol and case records): Dilating drops comprising of tropicamide 5% with phenylephrine 0.8% was used to dilate the pupil. The biodata of patients including name, date of birth and gender were fed into the OCT machine for normative database analysis. After pupils were dilated, the patient was seated in front of the OCT machine, the head resting on the support to keep it motionless. Then, the eye (OD/OS) (Oculus Dextrus/Oculus Sinister) and the type of scan, which was retina map in this case, were selected and the scanning started. The patient was instructed to look into the machine at the central green cross. Once the macula came into focus, the examiner clicked the capture button on the joystick. The OCT finally provided 7-line high resolution raster as well as 6 mm ×

6 mm retinal thickness map. All seven OCT cuts were analysed and the largest measure of retinal thickness was recorded.

The retinal thickness map or ETDRS (Early Treatment of Diabetic Retinopathy Study) map divides the macula into nine regions with three concentric rings measuring 1 mm (innermost ring), 3 mm (inner ring) and 5 mm in diameter (outer ring) centred on the fovea. The innermost 1 mm ring is the fovea while the 3 mm inner ring and 5 mm outer ring is further divided into four equal regions (superior, inferior, nasal and temporal) representing the parafoveal and perifoveal area respectively.

The macular thickness of the central foveal zone (innermost ring) and the parafoveal zone (inner ring) were obtained. The inner ring measurement was taken as the average reading of the four quadrants.

After doing OCT, the changes in cystoid spaces, the changes in Hyper-Reflective Foci (HRF), changes in SMD height, height and regeneration of EZ were analysed at each subsequent visit and compared to the baseline.

During follow-up, a comprehensive ocular examination was done which included BCVA, IOP, anterior and posterior segment examinations. OCT was done in the above mentioned manner. Then change analysis was done which displayed the increase or decrease in macular oedema in the retinal thickness map and morphological changes in the raster line of the current follow-up, with respect to the baseline.

In cases of relapse and cases that did not attain expected decrease in macular thickness after first injection, reinjection was given. Relapse was suspected in those patients who showed increase in macular thickness on OCT and decrease in BCVA, after complete or partial resolution of Macular Oedema (ME) in previous follow-up visits.

# **STATISTICAL ANALYSIS**

The paired t-test and chi-square tests were used for the comparison of data. For all statistical test, a p-value of <0.05 was considered statistically significant.

# RESULTS

During the study period, a total of 45 patients underwent IVB. Out of the 45 patients, 15 were excluded from the study for the following reasons: eight patients had follow-up data for less than six months, in four patients OCT analysis was not possible because of vitreous haemorrhage, two patients needed intravitreal injection in spite of previous photocoagulation and one patient in spite of previous vitrectomy, needed injection. Remaining 30 patients (32 eyes) fulfilled the inclusion criteria.

The mean age of the study population was  $62.78\pm13.69$  years (range: 40-85 years); of which 30% were females (9) and 70% were males (21) [Table/Fig-1]. Patients were followed-up for mean duration of  $6.9\pm1.15$  months (range 6-10 months).

Age group in years	Number of patients (%)		
40-50	6 (20%)		
51-60	5 (16.66%)		
61-70	12 (40%)		
71-80	6 (20%)		
81-90	1 (3.33%)		
Males 21 (70%)			
Females	9 (30%)		
[Table/Fig-1]: Age and gender distribution of study patients.			

The most common indication for the injection is shown in [Table/Fig-2]. All patients underwent retinal OCT at baseline, one month, three months and six months.

The mean pre-injection 1 mm CFT was  $445.28\pm155.87$  µm at baseline that decreased to a mean of  $334.44\pm100.42$  µm at one month, at three months to  $332.84\pm101.20$  µm and at six months to

Causes of macular oedema	Number of eyes (%)	
Diabetic Macular Oedema (DME)	16 (50%)	
Retinal Vein Occlusion (RVO)	10 (31.25%)	
Choroidal Neo-vascular Membrane (CNVM)	5 (15.62%)	
Hypertensive retinopathy with macular oedema	1 (3.12%)	
Total	32 (100%)	
[Table/Fig-2]: Causes of macular oedema.		

 $330.75\pm103.17$  µm. The reduction in CFT noticed from baseline to one month post-injection was statistically significant (p<0.001). But further reduction in CFT from one month to three months and six months in present study was not statistically significant [Table/Fig-3].

Time duration	Central foveal thickness Mean (±Standard deviation)		
Pre-operative (Baseline)	445.28 (±155.87)		
1 month	334.44 (±100.42) (p<0.001)		
3 months	332.84 (±101.20) (p=0.230)		
6 months	330.75 (±103.17) (p=0.213)		
[Table/Fig-3]: Mean central foveal thickness at pre-operative , 1 month, 3 months, and 6 months.			

Similarly, the mean pre-injection 3 mm PFT was  $452.70\pm131.95 \mu m$  at baseline that decreased to a mean of  $353.09\pm100.92 \mu m$  at one month, at three months to  $351.60\pm99.56 \mu m$  and at six months to  $350.20\pm97.05 \mu m$ . The reduction in PFT noticed from baseline to one month post-injection was statistically significant (p<0.001). However, further reduction in PFT from one month to three months and six months was not statistically significant [Table/Fig-4].

Time duration	Parafoveal thickness Mean (±Standard deviation)		
Pre-operative (Baseline)	452.70 (±131.95)		
1 month	353.09 (±100.92) (p<0.001)		
3 months	351.60 (±99.56) (p=0.285)		
6 months	350.20 (± 97.05) (p=0.219)		
[Table/Fig-4]: Parafoveal thickness at pre-operative, 1 month, 3 months, and 6 months.			

The improvement in BCVA was noted. At one month, the mean BCVA improved from 1.03 at baseline to 0.61, which was statistically significant (p<0.001). At three months and six months, the BCVA further improved to 0.43 and 0.31 respectively, both of which were statistically significant from the baseline (p<0.001) [Table/Fig-5].

Time duration	Mean BCVA (LogMar)		
Pre-operative (Baseline)	1.03		
1 month	0.61 (p<0.001)		
3 months	0.43 (p<0.001)		
6 months 0.31 (p<0.001)			
[Table/Fig-5]: Best corrected visual acuity (BCVA).			

Morphological changes at baseline then at one, three and six months follow-up are mentioned in [Table/Fig-6].

The IOP spike was observed in 5% of cases post IVB. The elevation in IOP was mild and did not require any specific treatment.

Post-injection mild anterior chamber reaction was observed in 5 eyes (15.62%), but it resolved within 7-10 days with topical corticosteroids. At six months follow-up, no other serious ocular or systemic adverse effects to the injection were reported.

The cases that did not show complete resolution of macular oedema on OCT after first injection were subjected to repeat IVB. Of the total 32 eyes, 16 eyes (50%) received second injection of IVB after reviewing OCT at 1<sup>st</sup> month follow-up and 9 eyes (28.12%) received third injection IVB after reviewing OCT at 3<sup>rd</sup> month follow-up. At six months follow-up, OCT of 5 (15.62%) eyes did not show total resolution of macular oedema. Two patients (6.25%) did not require a second injection as macular edema in them resolved with a single injection. Hence, 1 eye was subjected to pars plana vitrectomy and remaining 4 eyes received injection intravitreal Triamcinolone acetate [Table/Fig-7-10].

	Number of eyes					
	Pre-operative	1 month	3 months	6 months		
A. Cys	A. Cystoid spaces:					
1	24 (100%)					
0		20 (83.33%)	18 (75%)	21 (87.5%)		
2		4 (16.66%)	6 (25%)	3 (12.5%)		
1: Present; 0: Resolved; 2: Increased.						
B. Hyper-reflective FOCI (HRF):						
1	15 (100%)					
0		13 (86.66%)	13 (86.66%)	15 (100%)		
2		2 (13.33%)	2 (13.33%)			
1: Pres	sent; 0: Decreased; 2: Inc	creased				
C. Serous Macular Detachment (SMD):						
1	5 (100%)	5 (100%)	4 (80%)	1 (20%)		
0			1 (20%)	4 (80%)		
2						
1: Present; 0: Resolved; 2: Increased.						
D. Ellipsoid Zone (EZ):						
1	12 (100%)	9 (75%)	4 (33.33%)	2 (16.66%)		
2		3 (25%%)	8 (66.6%)	10 (83.33%)		
1: Disrupted; 2: Regenerated						
Frankle (Fig. Cl. Magginglash share) also an an						

[Table/Fig-6]: Morphological change

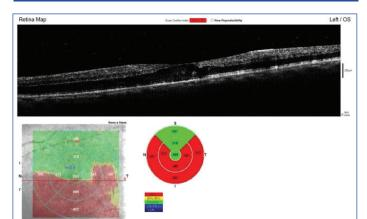

**[Table/Fig-7]:** The baseline SD-OCT shows disruption of foveal contour, intraretinal cystoid spaces, HRF and distortion of EZ with Central Macular Thickness (CMT) on ETDRS and.\_\_\_\_\_

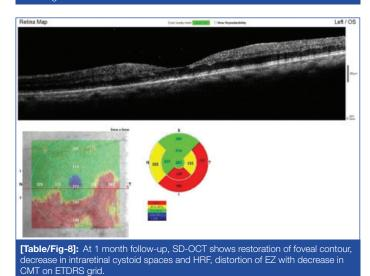

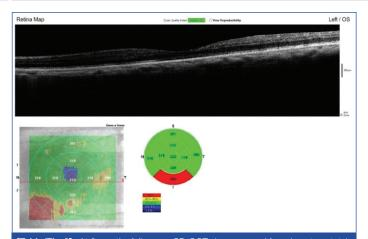

[Table/Fig-9]: At 3 months follow-up, SD-OCT shows normal foveal contour, total resolution in intraretinal cystoid spaces and HRF, regenerating EZ, improvement of CMT on ETDRS grid.

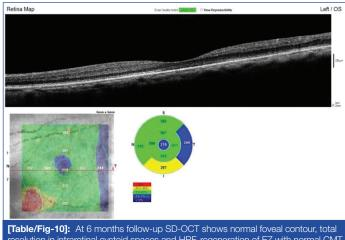

resolution in intraretinal cystoid spaces and HRF, regeneration of EZ with normal CMT on ETDRS grid compared to baseline.

# DISCUSSION

The result of this study demonstrated that IVB is efficacious as a primary treatment of macular oedema as 84.37% of eyes showed improvement in macular oedema as seen on SD-OCT and improvement in vision as well. According to pro-renata regimen, 16 eyes (50%) were given a second injection of IVB after 1<sup>st</sup> month follow-up and 9 eyes (28.12%) were given a third injection IVB after the 3<sup>rd</sup> month follow-up.

Also, the present study assessed other OCT morphological changes like cystoid spaces, SMD, HRF, EZ which influenced the final functional outcomes.

The BOLT study [7] found that the central macular thickness reduced from  $507\pm145 \ \mu m$  at baseline to  $378\pm134 \ \mu m$  (p<0.001) at 12 months post-injection IVB, whereas it reduced to a lesser extent in the laser group, from  $481\pm121 \ \mu m$  to  $413\pm135 \ \mu m$  (p=0.02) and the mean ETDRS BCVA at 12 months was  $61.3\pm10.4$  in the IVB group and  $50.0\pm16.6$  in the laser arm (p=0.006).

The VIBRANT study [8] was a double masked, multicenter trial, conducted to study intravitreal aflibercept for macular oedema following branch RVO and compared the drug to macular laser. The study concluded anti-VEGFs to be superior to laser. Hence, anti-VEGFs acquired increasing intraocular use and this caused a paradigm shift in the treatment of macular oedema. It is now being used intravitreally for DME, Retinal Vein Occlusion (RVO), Choroidal Neovascular Membrane (CNVM) and for stage 3+retinopathy of prematurity.

The MARVEL study [9] was a randomised, double-masked, controlled study of the efficacy and safety of IVB versus ranibizumab in the treatment of macular oedema due to branch RVO, which concluded both the drugs to be equally effective.

A number of head to head trials namely CATT trial, IVAN trial, MANTA, LUCAS an GEFAL were conducted worldwide [10-14] on a wide range of patients to asses the efficacy of FDA approved ranibizumab, over bevacizumab. The CATT study measured the mean change in visual acuity over a period of two years and concluded bevacizumab to be equally effective as ranibizumab. GEFAL and MANTA trial concluded that bevacizumab is no inferior to ranibizumab in efficacy and safety. However, the added advantage of bevacizumab is its cost effectiveness, which has given it an upper hand especially in a developing country like India.

In light of the above information, this retrospective study was conducted to review eyes with macular oedema receiving at least one IVB followed-up for a period of six months.

The results of this study indicate that bevacizumab increases visual acuity, reduces macular thickness and improves morphology irrespective of the type of macular oedema (focal or diffuse) and the retinal pathology causing it. Over the time, the number of patients requiring reinjection reduced from 50% to 28.12%, which indicates bevacizumab might have a beneficial cumulative effect, but further studies are necessary to prove this.

Arevalo JF et al., conducted a similar study on primary IVB for treatment of diffuse DME and found that mean central macular thickness at baseline by OCT was  $387.0\pm182.8$  µm and decreased to a mean of  $287.9\pm102.4$  at end of one month which was statistically significant; reduced to  $282.8\pm115.6$  µm at three months and  $275.7\pm108.8$  µm at six months, which was not statistically significant from the 1<sup>st</sup> month [15]. Similarly in this study, CFT was  $445.28\pm155.87$  µm at baseline that decreased to a mean of  $334.44\pm100.42$  µm, which was statistically significant; reduced to  $332.84\pm101.20$  µm at three months and  $330.75\pm103.17$  µm at six months, which was not statistically significant from the 1<sup>st</sup> month and  $330.75\pm103.17$  µm at six months, which was not statistically significant from the 1<sup>st</sup> month.

In the above study final BCVA analysis demonstrated that 32 (41.1%) eyes remained stable, 43 (55.1%) improved  $\geq$ 2 ETDRS lines of BCVA, and 3 (3.8%) decreased  $\geq$ 2 ETDRS lines of BCVA [15]. Similar changes were also noted in this study. Tehmina J et al., Lam DS et al. and Hou J et al., also conducted similar studies to the present study [16-18].

Jain P et al., in their study found endophthalmitis in 0.08% cases and IOP rise in 0.9% cases [6]. Similarly in this study, IOP spikes occurred in 5% of cases post-injection, which came down to normal without any treatment. Sermsiri S et al., in their study found that non-fatal myocardial infarction or IHD occurred only 0.33% of cases in the IVB group [2]. Campbell RJ et al., found that neither ranibizumab nor bevacizumab was associated with significant risks of ischemic stroke, acute myocardial infarction, congestive heart failure, or venous thromboembolism [19]. This study showed similar results as, there were no serious ocular and systemic adverse effect with the drug.

### Limitation(s)

This study was short termed, non-randomised and retrospective. Due to this, the study was unable to estimate the long-term efficacy and safety of the drug. As the study is non-randomised with no control group, it cannot infer if some improvement in macular oedema was due to improvement in systemic health of the patients.

## CONCLUSION(S)

IVB in present study was found to be effective for treatment of macular oedema due to retinal pathologies because of DME, RVO, CNVM and hypertensive retinopathy with macular star. Certain pathology, due to early detection and diagnosis, responded to a single injection, whereas others required two to three injections. OCT was found to be very effective tool in qualitative and quantitative assessment of macular oedemas along with microstructural features.

## REFERENCES

- Kent D, Vindres S, Campochiaro P. Macular oedema: The role of soluble [1] mediators. Br J Ophthalmol. 2000;84(5):542-45.
- Sermsiri S, Usa C, Suthasinee K, Olivia W, Claudia G, Tanapat R, et al. Real-[2] world safety of intravitreal bevacizumab and ranibizumab treatments for retinal diseases in Thailand: A prospective observational study. Clin Drug Investig. 2018:38(9):853-65.
- George T, Peter K. Optical coherence tomography imaging of macular oedema. [3] Br J Ophthalmol. 2014;98(Suppl II):ii24-29.
- [4] Adhi M, Aziz S, Muhammad K, Adhi MI. Macular thickness by age and gender in healthy eyes using spectral domain optical coherence tomography. PLoS ONE. 2012:7(5):e37638.
- John A, Andrew E, Deepson S, Pamela R, Norman W. The relative clinical [5] effectiveness of ranibizumab and bevacizumab in diabetic macular oedema: An indirect comparison in a systematic review. Brit Med J. 2012;345:e5182.
- Jain P, Sheth J, Anantharaman G, Gopalakrishnan M. Real-world evidence of [6] safety profile of intravitreal bevacizumab (Avastin) in an Indian scenario. Indian J Ophthalmol. 2017;65:596-602.
- Michaelides M, Kaines A, Hamilton RD, Fraser-Bell S, Rajendram R, Quhill F, et [7] al. A prospective randomized trial of intravitreal bevacizumab or laser therapy in the management of diabetic macular edema (BOLT study) 12-month data: Report 2. American Academy of Ophthalmology. 2010;117(6):1078-86.
- [8] Campochiaro PA, Clark WL, Boyer DS, Heier JS, Brown DM, Vitti R, et al. Intravitreal aflibercept for macular edema following branch retinal vein occlusion: The 24-week results of the VIBRANT study. American Academy of Ophthalmology. 2015;122(3):538-44.

[9] Narayanan R, Panchal B, Das T, Chhablani J, Jalali S, Ali MH. MARVEL study group. A randomised, double-masked, controlled study of the efficacy and safety of Intravitreal bevacizumab versus ranibizumab in the treatment of macular oedema due to branch retinal vein occlusion: MARVEL Report No 1. Br J Ophthalmol. 2015;99(7):954-59.

- [10] CATT Research Group, Martin DF, Maguire MG, Ying GS, Grunwald JE, Fine SL, et al. Ranibizumab and bevacizumab for neovascular age-related macular degeneration. N Engl J Med. 2011;364(20):1897-08.
- [11] Chakravarthy U, Harding SP, Rogers CA, Downes SM, Lotery AJ, Culliford LA, et al. Alternative treatments to inhibit VEGF in age-related choroidal neovascularisation: 2-year findings of the IVAN randomized controlled trial. Lancet. 2013;382(9900):1258-67.
- [12] Ehlers JP. The MANTA 1-year results: The anti-VEGF debate continues. Br J Ophthalmol. 2013;97(3):248-50.
- Berg K, Pedersen TR, Sandvik L, Bragadóttir R. Comparison of ranibizumab [13] and bevacizumab for neovascular age-related macular degeneration according to LUCAS treat-and-extend protocol. American Academy of Ophthalmology. 2015;122(1):146-52.
- [14] Kodjikian L, Souied EH, Mimoun G, Mauget-Faÿsse M, Behar-Cohen F, Decullier E, et al. Ranibizumab versus bevacizumab for neovascular age-related macular degeneration: Results from the GEFAL noninferiority randomized trial. American Academy of Ophthalmology. 2013;120(11):2300-09.
- Arevalo JF, Sanchez JG, Wu L, Maia M, Alezzandrini AA, Brito M, et al. Primary [15] intravitreal bevacizumab for diffuse diabetic macular edema: The Pan-American Collaborative Retina Study Group at 24 months. American Academy of Ophthalmology. 2009;116(8):1488-97.
- [16] Tehmina J, Samina J, Haroon T, Uzma H. Visual outcome after intravitreal avastin (bevacizumab) for persistent diabetic macular edema. Pakistan Journal of Ophthalmology. 2011;27(4):187-90.
- [17] Lam DS, Lai TY, Lee VY, Chan CK, Liu DT, Mohamed S, et al. Efficacy of 1.25 MG versus 2.5 MG intravitreal bevacizumab for diabetic macular edema: Six-month results of a randomized controlled trial. Retina. 2009;29(3):292-99.
- [18] Hou J, Tao Y, Jiang YR, Li XX, Gao L. Intravitreal bevacizumab versus triamcinolone acetonide for macular edema due to branch retinal vein occlusion: A matched study. Chin Med J (Engl). 2009;122(22):2695-99.
- Campbell RJ, Gill SS, Bronskill SE, Paterson JM, Whitehead M, Bell CM. [19] Adverse events with intravitreal injection of vascular endothelial growth factor inhibitors: Nested case-control study. Brit Med J. 2014;37(9):723-33.

### PARTICULARS OF CONTRIBUTORS:

- Professor and Head, Department of Ophthalmology, Bharati Vidyapeeth (Deemed to be University) Medical College and Hospital, Sangli, Maharashtra, India. Junior Resident, Department of Ophthalmology, Bharati Vidyapeeth (Deemed to be University) Medical College and Hospital, Sangli, Maharashtra, India.
- 2.
- Vitreoretina Consultant, Department of Ophthalmology, Bharati Vidyapeeth (Deemed to be University) Medical College and Hospital, Sangli, Maharashtra, India. 3
- Vitreoretina Consultant, Department of Ophthalmology, Bharati Vidvapeeth (Deemed to be University) Medical College and Hospital, Sangli, Maharashtra, India,

### NAME, ADDRESS, E-MAIL ID OF THE CORRESPONDING AUTHOR: Dr. Nimisha Lahkar.

Junior Resident, Department of Ophthalmology, Bharati Vidyapeeth (Deemed to be University) Medical College and Hospital, Sangli, Maharashtra, India. E-mail: nimishalhkr427@gmail.com

### AUTHOR DECLARATION:

- Financial or Other Competing Interests: None
- Was Ethics Committee Approval obtained for this study? Yes
- Was informed consent obtained from the subjects involved in the study? Yes
- For any images presented appropriate consent has been obtained from the subjects. NA

PLAGIARISM CHECKING METHODS: [Jain H et al.]

- Plagiarism X-checker: Mar 12, 2020
- Manual Googling: Apr 08, 2020
- iThenticate Software: May 22, 2020 (13%)

Date of Peer Review: Apr 01, 2020 Date of Acceptance: Apr 09, 2020 Date of Publishing: Jun 01, 2020

ETYMOLOGY: Author Origin

Date of Submission: Mar 12, 2020